NARINGIN AND RUTIN PREVENT D-GALACTOSAMINE-INDUCED HEPATIC INJURY IN RATS VIA ATTENUATION OF THE INFLAMMATORY CASCADE AND OXIDATIVE STRESS

Mona Mahmoud, Ass. Prof., PhD
Department of Pharmacology and Toxicology,
Faculty of Pharmacy, Zagazig University, Zagazig, Egypt
Dalia Hamdan, PhD
Department of Pharmacognosy,
Faculty of Pharmacy, Zagazig University, Zagazig, Egypt
Michael Wink, Prof., PhD
Institute of Pharmacy and Molecular Biotechnology,
Heidelberg University, ImNeuenheimer Feld , Heidelberg, Germany
Assem El-Shazly, Prof., PhD
Department of Pharmacognosy,
Faculty of Pharmacy, Zagazig University, Zagazig, Egypt

Abstract
    The dried stems and leaves of *Citrus jambhiri* Lush. (Rutaceae) were extracted with aqueous methanol and the extracts were fractionated using light petroleum, chloroform and ethyl acetate. Column chromatography of the ethyl acetate fractions resulted in the isolation of naringin, rutin, hesperidin, and neohesperidin. Their structures were identified by MS and different NMR techniques. Liquid chromatography-electrospray ionization-mass spectrometry (LC-ESI-MS) of these fractions allowed the identification 7 flavonoid glycosides. Hepatoprotective properties of naringin and rutin were evaluated in d-galactosamine (d-GalN)-induced hepatic injury in rats. d-GalN increased serum aminotransferase activity, total bilirubin, liver tumor necrosis factor-α level (TNF-α), hepatic lipid peroxidation, nuclear factor κB and decreased hepatic glutathione content, IL-10 levels and the IL-10/TNF-α ratio. These changes were attenuated in rats pretreated with rutin and naringin (40 mg/kg body weight). They increased liver IL-10 levels and the IL-10/TNF-α ratio. Rutin but not naringin down-regulated NF-κB gene expression and decreased gamma-glutamyltransferase (GGT) activity.

141

Keywords: Citrus jambhiri, naringin, rutin, d-galactosamine, TNF-α, IL-10

Introduction

Liver diseases are a major medical problem worldwide and affect a large population of people especially in Egypt (Farghali *et al*., 2009). Inflammation and the generation of reactive oxygen species (ROS) play a key role in pathological changes in the liver (Stehbens, 2003; Wu *et al*., 2006). In acute liver injury, the apparent cell damage is not only due to direct effects of the involved drug, toxin, viral or other cause, but also due to a secondary release of pro-inflammatory mediators from activated Kupffer, stellate, and sinusoidal endothelial cells, thus creating a vicious circle. One of the most important pro-inflammatory cytokines stimulated during liver injury is TNF-α. It can induce necrosis of hepatocytes *in vivo* or *in vitro* and is elevated in acute and chronic liver diseases. Apparently TNF-α plays a major role in liver damage which is associated with a ischemia reperfusion (I/R) injury in rats. Using infliximab, a monoclonal antibody against TNF-α, can partially protect against liver I/R injury (Mahmoud *et al*., 2012). IL-10 is an important anti-inflammatory cytokine (Pestka *et al*., 2004) which can protect mice from death during septic peritonitis (van der Poll *et al*., 1995).

Flavonoids are a widespread group of naturally occurring antioxidants and anti-inflammatory agents in plants. They widely occur in vegetables, fruits, nuts, seeds, leaves, flowers and barks of plants (Middleton *et al*., 2000) and are important active components of many medicinal plants (van Wyk and Wink, 2004). Medicinally used flavonoids include rutin and naringin.

Citrus species are a rich source for flavonoids. Rough lemon (*Citrus jambhiri* Lush.) is one of the commercially used *Citrus* species. It is a large tree which derived as a hybrid between mandarin (*Citrus reticulata*) and lemon (*Citrus medica*). Chemical composition and biological activities of the fruit peel of *C. jambhiri* grown in Egypt have been reported previously by our research team (El-Readi *et al*., 2010; Hamdan *et al*., 2010, 2011). Recently, the fruit peel of a Sudanese variety was investigated for its minerals content, essential oil composition and physicochemical properties (Mohammed *et al*. 2013).

In this study, the flavonoid composition of an ethyl acetate fractions of an aqueous methanol extract from stems and leaves of *C. jambhiri* was investigated. In addition, a potential hepatoprotective effect and the possible underlying mode of action of the major flavonoids (naringin and rutin) on d-galactosamine-induced liver injury (similar to viral hepatitis) were evaluated in rats.

Material and methods
Plant material.

Stems and leaves of rough lemon (*C. jambhiri* Lush.; Rutaceae), were collected from the Research Station of the Faculty of Agriculture, Benha University, Egypt in March 2010. The identity of the plants was confirmed by Prof. Dr. B. M. Houlyel, Dept. of Pomology, Faculty of Agriculture, Benha University, Egypt. A voucher specimen was deposited in the Herbarium of the Department of Pharmacognosy, Faculty of Pharmacy, Zagazig University, Egypt (accession no. P-80 -1).

Instruments

Electron impact mass spectra (EIMS) were recorded on a MAT 8200 (Bremen, Germany) instrument with an electron energy of 70eV. In case of FAB-MS, 3-nitrobenzyl alcohol was used as a matrix. NMR spectra (^{1}H and ^{13}C) were recorded on a Mercury 300 and VARIAN 500 instrument (Darmstadt, Germany) at 300 and 500 MHz for ^{1}H measurements and 75 and 125 MHz for ^{13}C measurements, respectively. CD_3OD, and DMSO-d_6 were used as solvents. Chemical shifts are given in ppm with TMS as internal standard. APT, 2D-NMR, H-H COSY and HMPQC experiments were carried out to obtain reliable assignments. Experimental data were processed using MestRe-C software. Qualitative and quantitative determination of the flavonoids in the ethyl acetate fractions were carried out by LC-ESI/MS (negative ion mode) as described by Hamdan *et al*. (2011).

Extraction and fractionation

Dried stems (2.5kg) and leaves (700g) of *C. jambhiri* were exhaustively extracted with 80% aqueous methanol (3×9 L and 3×3 L, respectively) at room temperature. The methanol extracts were filtered, concentrated under reduced pressure to yield 500g of a brownish-green residue and 101g of viscous dark green residue, respectively. The residues were suspended in methanol–water (1:9) and partitioned against light petroleum (b.p. 60–80°C), dichloromethane and ethyl acetate. The organic solvents of stems were evaporated under vacuum using rotary evaporator at lower temperature to yield 18, 17 and 11g of a final residue; the leaf extract yielded 14, 6.5 and 5g of a final residue, respectively.

Isolation of flavonoids

The dried ethyl acetate fraction of the leaves (4g) and stems (8g) were individually applied on the top of silica gel columns (60 to 230 mesh; Fluka, Buchs, Switzerland) at room temperature. The columns were packed in dichloromethane and eluted with a gradient using a mixture of dichloromethane-methanol as a mobile phase. Fractions were collected,

concentrated under reduced pressure and monitored on pre-coated TLC plates (Silica gel 60 F_{254}, Merck, Darmstadt, Germany) and a mixture of chloroform-methanol-water (6: 4: 0.5 v/v/v) and ethyl acetate - formic acid-acetic acid-water(10:1.1:1.1:2.6 v/v/v/v) for TLC development. Spots were visualized by UV or by spraying with 10% (v/v) NH_4OH or H_2SO_4 in water followed by heating at 105 ºC for 5 min. Rutin, naringin, hesperidin and neohesperidin were isolated and purified. The purity of compounds was confirmed by TLC and HPLC and NMR analysis.

Animals

Twenty four adult male Wistar rats (180–200 g; Zagazig University, Zagazig, Egypt) were used in the present study. All the animals were maintained under standard husbandry condition with food and water *ad libitum*. The experimental procedures were approved by the Institutional Animal Ethics Committee of the Faculty of Pharmacy, Zagazig University (approval number P1/3/2013) and animals were handled following the International Animal Ethics Guidelines, ensuring minimum animal suffering.

Study protocol

Rats were randomly divided into four experimental groups (six animals each): control, d-GalN, naringin (40mg/kg) and rutin (40mg/kg). Control group received only the vehicle (normal saline). The d-GalN group received 800 mg/kg d-GalN, dissolved in normal saline and given i.p as a single dose. Naringin and rutin (suspended in gum acacia solution, 10mg/ml saline w/v) were applied by orogastric gavage. One hour later, rats of the flavonoid groups were injected i.p with d-GalN. Twenty later rats were anaesthetized with a subcutaneous injection of 1.2 g/kg urethane (Sigma, St. Louis, MO, USA); blood was collected from the retro-orbital plexus and centrifuged (3000x *g*, 4°C, 20 min) for the separation of plasma. The obtained plasma was used to analyze liver enzymes and total bilirubin. Thereafter, animals were sacrificed by cervical dislocation and livers were dissected and washed with cold saline. Livers were divided into two parts: one part was immediately flash-frozen in liquid nitrogen and kept at -80 °C for measurement of tissue parameters and the other part was kept in 10% formalin for histopathological examination.

Pharmacological study
Biochemical analysis

Liver enzyme tests. The plasma alanine aminotransferase (ALT), aspartate aminotransferase (AST), gamma-glutamyltransferase (GGT) activities and total bilirubin level were measured using commercially available analytical kits (Biodiagnostic Co, Egypt).

Determination of oxidative stress. The generation of reactive oxygen species (ROS) in response to d-GalN-induced liver injury was evaluated in liver tissues by measuring the lipid peroxidation product malonedialdehyde (MDA) and reduced glutathione content (GSH). MDA and GSH were determined photometrically (spectrophotometer, Jenway®, England, UK) according to Wills (1987) and Ellman (1959), respectively.

Inflammation markers

Tumor necrosis factor alpha (TNF-α). TNF-α levels in liver homogenate weremeasured by sandwich ELISA according to the method of Maskos *et al*. (1998) using an ELISA kit (Quantikine, R&D system USA).

Interleukin-10 (IL-10). IL-10 levels in liver homogenate were determined by sandwich ELISA according to the method of Marconi et al. (1998) using an ELISA kit (Quantikine, R&D system USA).The IL-10 to TNF-α ratio was calculated.

Detection of the expression of nuclear factor kappaB(NF-κB) by RT-PCR. For the detection of NF-κB, total RNA was extracted from liver tissue homogenates using RNeasy purification reagent (Qiagen, Valencia, CA) according to the instructions of the manufacturer. RNA was photometrically quantified at 260/280 nm. cDNA was generated from 5 µg of total RNA using 20 pmololigo-dT and superscript AMV reverse transcriptase for 60 min at 37 °C. For PCR, cDNA was incubated with dNTPs (10mM), 10 x PCR buffer, 2.5 U Taq DNA polymerase, and 10 pmol of each primer. The reaction mixture was subjected to 40 cycles of PCR as follows: Denaturation at 95 °C for 1 min, annealing at 60 °C for 1 min and extension at 72 °C for 2 min. 10 µl of the PCR mixture was electrophoresed on a 2% agarose gel, stained with ethidium bromide, and visualized by ultraviolet light. For semiquantitative analysis a gel documentation system was used (BioDO, Analyser, Biometra, Göttingen, Germany). According to the amplification procedure, relative expression of each studied gene (R) was calculated according to the following the formula: densitometrical units of each studied gene/densitometrical units of beta actin (a house keeping gene). Primer sequence was as following:

Forward 5_-GCG CAT CCA GAC CAA CAA TAA C-3_

Reverse 5_-GCC GAA GCT GCA TGG ACA CT- 3_

Histopathological study. Liver tissues were fixed in10% formalin and embedded in paraffin. Sections of 5 µm thickness were stained with hematoxylin and eosin (H & E) then examined under the light microscope to determine of histopathological changes.

Bioassay materials and reagents

      D-galactosamine was supplied by Sigma Chemicals (ST. Louis. Mo, USA)*.* Authentic compounds such as rutin, eriocitrin, neoeriocitrin, diosmetin-6-C-glucoside, narirutin, naringin, hesperidin, and neohesperidin were obtained from the Institute of Pharmacy and Molecular Biotechnology (Heidelberg University, Germany). In addition, methanol, dichloromethane, chloroform, petroleum ether, benzene, ethylacetate, formic acid, acetonitrile and other solvents used for extraction, separation and/or detection, which were of analytical grade, were obtained from Merck (Germany).

      Statistical analysis. Differences between groups were determined by one-way ANOVA using a multiple comparison procedure (Tukey *post hoctest*). A *P*-value of less than 0.05 was considered significant. Data are given as mean ± SEM. All statistical analyses were performed employing GraphPad Prism 5 (Graphpad Software, Inc., San Diego, CA).

Results and discussion
Identification of flavonoidal compounds

      The ethyl acetate fractions of stems and leaves were analyzed by LC-ESI/MS which is a rapid, powerful and efficient tool to identify flavonoid glycosides (Zhou, *et. al*., 2006; Ding, *et. al*., 2007). A total of 7 flavonoid glycosides (Table **1**) were identified in the leaf fraction including eriocitrin, diosmetin-6-C-glucoside, narirutin, naringin, hesperidin and neohesperidin with rutin being the most abundant followed by hesperidin and neohesperidin (Fig.**1A**). Analysis of the stem fraction revealed the presence of 6 compounds. The prominent component is hesperidin followed by eriocirin and naringin (Fig. **1B**). However, there is no evidence for the presence of neohesperidin in the stem. The identification of eriocirin, narirutin, and diosmetin-6-C-glucoside was based on MS data and elution order described in the literature (Dugo, *et al*., 2005), while the four other compounds (rutin, hesperidin and neohesperidin and naringin) were isolated (using silica gel column) and identified by MS, ^{1}H- and ^{13}C NMR and 2D-NMR analyses (Maltese *et al*., 2007; Hassan *et al*., 2012). Quantification of compounds in the ethyl acetate fractions were performed using standard calibration plots (Table **1**). Naringin and rutin were used for following pharmacological experiments. To our knowledge, the isolated and identified compounds from this study have not been reported before for stems and leaves of *C. jambhiri*.

Pharmacological study

      Effect of naringin and rutin on markers of d- GalN-induced hepatic injury

      In order to assess a potential hepatic injury induced by a d-GalN injection, serum transferase activities (AST, ALT and GGT)were measured

as markers of necrosis and total bilirubin. After 24 h of d-GalN injection, AST, ALT,GGT activities and total bilirubin were dramatically increased as compared to non-treated controls (P< 0.05; Table 2). Pretreatment of rats with naringin attenuated the increase in AST and ALT activities and total bilirubin level but had no effect on serum GGT activity. Rutin exerted a more potent hepatoprotective effect as evidenced by a reduction of all liver enzyme activities and of total bilirubin level as compared with the d-GalN group (P< 0.05; Table 2).

Histopathological changes in hepatic tissue after d-GalN administration

Liver sections from d-GalN treated rats revealed areas of portal cell infiltration with fibroblasts adjacent to congested portal vein and edematous hyalinized hepatic arterioles (Fig. 2B) as compared to normal rats (Fig.2A). Naringin treated rats showed random areas of coagulative necrosis infiltrated with eosinophiles (Fig. 2C). In rutin treated rats (Fig. 2D), the majority of hepatocytes were normal with mild interstitial aggregation and no portal reaction.

Local inflammatory changes and hepatic neutrophiles accumulation

D-GalN significantly increased the level of the pro-inflammatory cytokine TNF-α in liver tissues, reduced the anti-inflammatory cytokine and IL-10 levels and the IL-10/ TNF-α ratio as compared with the control group (P< 0.05; Fig.3). Hepatic TNF-α levels were markedly reduced in the both naringin and rutin-treated animals, as compared to the d-GalN control group. IL-10 and IL-10/ TNF-α ratio were significantly elevated in naringin and rutin-gavaged animals as compared with the d-GalN control group (P< 0.05; Fig.3).

Hepatic neutrophiles infiltration increased 24 h after d-GalN administration (Fig. 2B) especially in the portal region, compared with values of control rats (Fig. 2A). Naringin reduced neutrophiles infiltration to a lesser extent as compared to the d-GalN control group (Fig. 2C). Rutin markedly diminished hepatic neutrophils infiltration as compared with the d-GalN control group (Fig. 2D).There was no portal reaction in rutin-gavaged animals.

Effect of naringin and rutin on the hepatic gene expression of NF-κB

The expression of *NF-κB*, as revealed by RT-PCR, increased markedly 24h after d-GalN administration as compared to the non-treated control (P< 0.05; Fig.4). Pre-treatment with naringin failed to attenuate the increased expression of *NF-κB* as compared to the d-GalN control group (P> 0.05; Fig.4). However, hepatic *NF-κB* expression was markedly reduced in rutin group as compared with d-GalN control group (P< 0.05; Figure 4).

Effect of naringin and rutin on ROS production by d-GalN treatment

In liver tissues d-GalN administration caused an increased ROS production which was manifested by the depletion of GSH and the increase of the lipid peroxidation product, MDA as compared to control animals. When rats were pretreated with naringin or rutin, the GSH levels was elevated and MDA levels significantly reduced (P< 0.05, Table 2).

Our results clearly demonstrated that both naringin and rutin could suppress hepatic injury from d-GalN application, with rutin as a more potent drug. Oxidative stress is considered as one of the major causes of d-GalN-induced liver damage (Han et al., 2006). The increased production of free radicals resulting from oxidative stress can damage macromolecules such as lipids, proteins and nucleic acids. The present study demonstrated that d-GalN application caused a hepatic lipid peroxidation manifested by the production of MDA and depletion of hepatic GSH. The decreased concentration of GSH in liver which plays a key role in protective processes after d-GalN administration may be due to NADPH reduction or GSH utilization in the elimination of peroxides (Yadav *et al*. 1997). Treatment with rutin or naringin significantly decreased MDA, and elevated hepatic GSH content. These results suggest that both naringin and rutin might have a direct scavenging activity or stimulating effect on the antioxidative enzyme system. It was reported previously that rutin exerted a similar effect in CCl$_4$ treated rats (Khan *et al*., 2012). Naringin and rutin also have a direct antioxidant effects as they belong to flavonoids which contain one or more phenolic hydroxyl groups in their moiety, which are responsible for the antioxidant activity of flavonoids (Van Akre *et al*., 2000).

It seems that not the free radical generation in hepatic tissues but a marked inflammation is the main player in d-GalN –induced hepatotoxicity. Both rutin and naringin inhibited an inflammatory cell infiltration of the liver, TNF-α production, increased IL-10 levels andIL-10/TNF-α ratio. Only rutin administration resulted in down-regulation of NF-κB gene expression.

NF-κB is a major mediator of the inflammatory process and a key participant in innate and adaptive immune responses (Hayden and Ghosh, 2012; DiDonato *et al*., 2012). NF-κB is confined to the cytoplasm as a complex with a special inhibitor, IκBα, under the non-stimulated conditions. When Kupffer cells (KCs) are activated through TLR4, phosphorylation, a degradation of IκBα takes place (Sun *et al*., 2005). We reported previously that d-GalN increased TLR4 expression and TNF- α production (unpublished data). The inactive NF-κB-IκBα complex is dissociated and the free NF-κB translocates to the nucleus (Dyson and Komives, 2012). Once in the nucleus, NF-κB binds to target DNA sequences and causes expression of various inflammatory cytokine genes, such as those of TNF-α, IL-1β, IL-6 and IFN-γ

(Deng *et al*., 2012; Ren *et al*., 2012). This leads to the development of an acute inflammatory response. The present study showed that rutin administration improved the morphological changes and reduced inflammatory cell infiltration in hepatic tissues more than naringin. This may be attributed to a down-regulation of NF-κB gene expression rather than a rutin effect on TNF-α production or IL-10 levels. Naringin could not modulate NF-κB gene expression and thus it only moderately reduced the deleterious effects of d-GalN administration.

In the present study d-GalN- induced lipid peroxidation and inflammation; it interfered with liver cell membrane integrity and caused leakage of intracellular enzymes like ALT, AST and GGT. The observed elevation in the concentration of serum bilirubin after d-GalN treatment is also in agreement with a hepatic damage (Zhu *et al*., 2013). In this study, we could demonstrate that rutin significantly reduced ALT, AST and GGT activity and total bilirubin levels whereas naringin only moderately reduced ALT and AST activity and total bilirubin but had no effect on GGT activity. These results are in accordance with the previous finding that naringin possesses weaker anti-inflammatory effect than rutin (Manthey *et al*., 2001; Tripoli *et al*., 2007; Akondi *et al*., 2011; Sandhar *et al*., 2011).

Conclusion

Our data demonstrate that oxidative stress is not the main player in d-GalN induced hepatic injury. The potential role of NF-κB in d-GalN-induced hepatic injury is discussed and our experiments provide evidence that especially rutin rather than naringin could serve for treatment for liver diseases because of its more potent anti-inflammatory effect. The efficacy of rutin which is already used in phytotherapy to treat inflammations of veins (van Wyk and Wink, 2004) for liver inflammatory disorders needs to be established in clinical trials.

Acknowledgements

References:

Akondi, B. R.; Challa, S. R. & Akula, A. (2011). Protective effects of rutin and naringin in testicular ischemia-reperfusion induced oxidative stress in rats. J. Reprod. Infertil., 12, 209 – 214.

Cuyckens, F.; Ma, Y. L.; Pocsfalvi, G. & Cleays, M. (2000). Tandem mass spectral strategies for the structure characterization of flavonoids glycosides. Analysis 28, 888–895.

Deng, T.; Feng, X.; Liu, P.; Yan, K.; Chen, Y. & Han, D. (2013). Toll-like receptor 3 activation differentially regulates phagocytosis of bacteria and apoptotic neutrophils by mouse peritoneal macrophage. Immunol. Cell. Biol., 91, 52-59.

DiDonato, J. A.; Mercurio, F. & Karin, M. (2012). Review NF-κB and the link between inflammation and cancer. Immunol. Rev., 246, 379-400.

Ding, L.; Luo, X.; Tang, F.; Yuan, J.; Liu, Q. & Yao, S. (2007). Simultaneous determination of flavonoid and alkaloid compounds in Citrus herbs by high-performance liquid chromatography-photodiode arry detection-electrospray mass spectrometry. J. Chromatogr. B., 857, 202-209.

Dugo, P.; Lo, P. M.; Ohman, M.; Fazio, A.; Dugo, G. & Mondello, L. (2005). Determination of flavonoids in citrus juices by micro-HPLC-ESI/MS. J. Sep. Sci., 28, 1149 - 1156.

Dyson, H. J. & Komives, E. A. (2012). Role of disorder in IκBα-NF-κB interaction. IUBMB Life 64: 499–505.

Ellman, G. L. (1959). Tissue sulfhydryl groups. Arch. Biochem. Biophys., 82, 70-77.

El-Readi, M. Z.; Hamdan, D.; Farrag, N.; El-Shazly. A. & Wink, M. (2010). Inhibition of P-glycoprotein activity by limonin and other secondary metabolites from Citrus species in human colon and leukaemia cell lines. Eur. J. Pharmacol., 626, 139–145.

Farghali. H.; Cerny, D.; Kamenikova, L.; Martinek. J.; Horinek, A.; Kmonickova, E. & Zídek, Z. (2009). Resveratrol attenuates lipopolysaccharide-induced hepatitis in D-galactosamine sensitized rats: role of nitric oxide synthase 2 and heme oxygenase-1. Nitric Oxide 21, 216–225.

Hamdan, D.; El-Readi, M. Z.; Nibret, E.; Sporer, F.; Farrag, N.; El-Shazly, A. & Wink, M. (2010). Chemical composition of the essential oils of two Citrus species and their biological activity. Pharmazie 65, 134-137.

Hamdan, D.; El-Readi, M. Z.; Tahrani, A.; Herrmann, F.; Kaufmann, D.; Farrag, N.; El-Shazly, A. & Wink, M. (2011). Chemical composition and biological activity of Citrus jambhiri Lush. Food Chem., 127, 394 - 403.

Han, K. H.; Hashimoto, N.; Shimada, K.; Sekikawa, M.; Noda,T.; Yamauchi, H.; Hashimoto, M.; Chiji, H.; Topping, D. L. & Fukushima, M. (2006). Hepatoprotective effect of purple potato extract against D-galactosamine induced liver injury in rats. Biosci. Biotechnol. Biochem., 70, 1432–1437.

Hassan, W.; Al-Gendy, A.; Al-Youssef, H. & El-Shazely, A. (2012). Chemical constituents and biological activities of Senecio aegyptius var. discoideus Boiss. Z. Naturforsch., 67c, 144-150.

 Hayden, M. S. & Ghosh, S. (2012). Review NF-κB, the first quarter-century: remarkable progress and outstanding questions. Genes. Dev., 26, 203-34.

Khan, M. M.; Raza, S. S.; Javed, H.; Ahmad, A.; Khan, A.; Islam, F.; Safhi, M. M. & Islam, F. (2012). Rutin protects dopaminergic neurons from oxidative stress in an animal model of Parkinson's disease. Neurotox. Res., 22, 1–15.

Maltese, F.; Erkelens, C.; van der Kooy, F.; Hae Choi, Y. &Verpoorte, R. (2007). Identification of natural epimeric flavanone glycosides by NMR spectroscopy. Food Chem., 116, 575 –579.

Mahmoud, M. F.; El Shazly, S. M. & Barakat, W. (2012). Inhibition of TNF-α protects against hepatic ischemia-reperfusion injury in rats via NF-κB dependent pathway. Naunyn. Schmiedebergs. Arch. Pharmacol., 385, 465-471.

Manthey, J. A.; Grohmann, K. & Guthrie, N. (2001). Biological properties of citrus flavonoids pertaining to cancer and inflammation. Curr. Med. Chem., 8, 135 – 153.

Marconi, M.; Plebani, A.; Avanzini, M. A.; Maccario, R.; Pistorio, A.; Duse, M.; Stringa, M. & Monafo, V. (1998). IL-10 and IL-4 co-operate to normalize in vitro IgA production in IgA-deficient (IgAD) patients. Clin. Exp. Immunol., 112, 528-532.

Maskos, K.; Fernandez-Catalan, C.; Huber, R.; Bourenkov, G. P.; Bartunik, H.; Ellestad, G. A.; Reddy, P.; Wolfson, M. F.; Rauch, C. T.; Castner, B. J.; Davis, R.; Clarke, H. R.; Petersen, M.; Fitzner, J. N.; Cerretti, D. P.; March. C. J.; Paxton, R. J.; Black, R. A. & Bode, W. (1998). Crystal structure of the catalytic domain of human tumor necrosis factor-alpha-converting enzyme. Proc. Natl. Acad. Sci., USA 95, 3408-3412.

Middleton, E.; Kandaswami, C. & Theoharide, T. C. (2000). The effects of plant flavonoids on mammalian cells: implication for inflammation heart disease and cancer. Pharmacol. Rev., 52, 673–751.

Mohammed, A. M. A.; Ibrahim, A. M.; Omran, A. A.; Mohamed, M. E. & Elsheikh, S. E. M. (2013). Minerals content, essential oils composition and physicochemical properties of Citrus jambhiri Lush. (Rough Lemon) from the Sudan. Int. Lett. Chem. Phys. Astronom., 9, 25-30.

Pestka, S.; Krause, C. D.; Sarkar, D.; Walter, M. R.; Shi, Y. & Fisher, P. B. (2004). Interleukin-10 and related cytokines and receptors. Annu. Rev. Immunol., 22, 929-979.

Ren, S.; Zhang, S.; Li, M.; Huang, C.; Liang, R.; Jiang, A.; Guo, Y.; Pu, Y.; Huang, N.; Yang, J. & Li, Z. (2012). NF-κB p65 and c-Rel subunits promote

phagocytosis and cytokine secretion by splenic macrophages in cirrhotic patients with hypersplenism. Int. J. Biochem. Cell Biol., 45, 335–343.

Sandhar, H. K.; Kumar, B.; Prasher, S.; Tiwari, P.; Salhan M. & Sharma, P. (2011). A Review of phytochemistry and pharmacology of flavonoids. Int. Pharm. Sci., 1, 25 – 41.

Stehbens,W. E. (2003). Oxidative stress, toxic hepatitis, and antioxidants with particular emphasis on zinc. Exp. Mol. Pathol., 75, 265–276

Sun, D.; Chen, D.; Du, B. & Pan, J. (2005). Heat shock response inhibits NF-kappaB activation and cytokine production in murine Kupffer cells. J. Surg. Res., 129, 114–121.

Tripoli, E.; La Guardia, M.; Giammanco, S.; Di Majo, D. & Giammanco, M. (2007). *Citrus* flavonoids: molecular structure, biological activity and nutritional properties: A review. Food Chem., 104, 466 – 479.

Van Akre, F. A. A.; Schouten, O.; Haenen, G. R.;Van Dervijgh, W. J. F. & Bast , A. (2000). Flavonoids can replace α-tocopherolsas an antioxidant. FEBS Lett., 473, 145–148.

vanderPoll, T., Marchant, A., Buurman, W. A., Berman, L., Keogh, C. V., Lazarus D. D., et al., (1995). Endogenous IL-10 protects mice from death during septic peritonitis. J. Immunol., 155, 5397-5401.

van Wyk, B-E. & Wink, M. (2004). Medicinal plants of the world: an illustrated scientific guide to important medicinal plants and their uses, 1st ed. Timber Press, Portland, Ore, USA.

Wills, E. D. (1987). Evaluation of lipid peroxidation in lipids and biological membranes. In: Biochemical Toxicology: A practical approach. Edited by Snell K, Mullock B, Oxford: IRL Press, pp.127-152.

Wu, D.; Zhai, Q. & Shi, X. (2006). Alcohol-induced oxidative stress and cell responses. J. Gastroenterol. Hepatol., 21 Suppl.3, S26–S29

Zhou, D. Y.; Xu, Q.; Xue, X. Y.; Zhang, F. F. & Liang, X. M. (2006). Identification of O-diglycosyl flavanones in Fructus aurantii by liquid chromatography with electrospray ionization and collision-induced dissociation mass spectrometry. J. Pharm. Biomed. Anal., 42, 441-448.

Zhou, Y.; Park, C. M.; Cho, C. W. & Song, Y. S. (2008). Protective effect of pinitol against D-galactosamine-induced hepatotoxicity in rats fed on a high-fat diet. Biosci. Biotechnol. Biochem., 72,1657-1666.

Zhu, H.; Zhan, Y.; Hu, X.; Yi, C.; Zhong, S.; Wang, Y. & Yang, F. (2013). The effects of high-dose qinggan huoxue recipe on acute liver failure induced by d-galactosamine in rats. Evid. Based Complement. Alternat. Med., doi: 10.1155/2013/905715

Table 1

Qualitative and quantitative analysis of flavonoid in the leaf and stem of *Citrus jambhiri* using LC-ESI/MS

Compound	RRt*	RRt**	m/z***	Leaf (w/w%)	Stem (w/w%)
Eriocitrin	1.26	1.25	595/287	0.54	1.09
Rutin	1.36	1.40	609/301	0.73	0.45
Diosmetin-6-C-glucoside	1.41	1.42	461	0.21	0.28
Narirutin	1.45	1.45	579/271	0.09	0.05
Naringin	1.52	1.53	579	0.27	0.66
Hesperidin	1.56	1.56	609/301	0.61	2.10
Neohesperidin	1.63	1.67	609	0.09	-

* Maesured relative retention time

** Reporeted relative retention time (Dugo, *et al*., 2005).

*** Glycoside/aglycone

Table 2

Effect of d-galactosamine-induced liver injury (d-GalN, 800mg/kg, single IP dose) and oral administration of naringin and rutin (40mg/kg) on liver enzymes (serum ALT, AST and GGT activities), total bilirubin, liver GSH and MDA (pg/mg. tissue) levels.

Parameters	Control	d-GalN	Naringin	Rutin
ALT (U/L)	52 ± 6	$6524^* \pm 549.4$	$1180^{@} \pm 73.34$	$458.3^{@} \pm 28.42$
AST (U/L)	135.8 ± 5.7	$6859^* \pm 790.7$	$1176^{@} \pm 70.33$	$545.3^{@} \pm 30.32$
GGT (U/L)	0.67 ± 0.21	$8.0^* \pm 1.4$	5.58 ± 0.20	$1.58^{@} \pm 0.20$
T. bilirubin (mg/dL)	0.02 ± 0.002	$0.37^* \pm 0.07$	$0.06^{@} \pm 0.01$	$0.20^{@\#} \pm 0.016$
Liver GSH	51.83 ± 2.7	$31.97^* \pm 2.25$	$46.13^{@} \pm 2.55$	$46.87^{@} \pm 2.54$
Liver MDA	3.1 ± 0.38	$6.65^* \pm 0.43$	$3.39^{@} \pm 0.39$	$4.73^{@} \pm 0.60$

Results are expressed as mean $\pm$ SE. (*) significant difference compared to normal control group (@) significant difference compared to d-GalN treated group and (#) significant difference from naringin 100 at $p < 0.05$. n = 6; by One Way ANOVA and Tukey post hoc test.
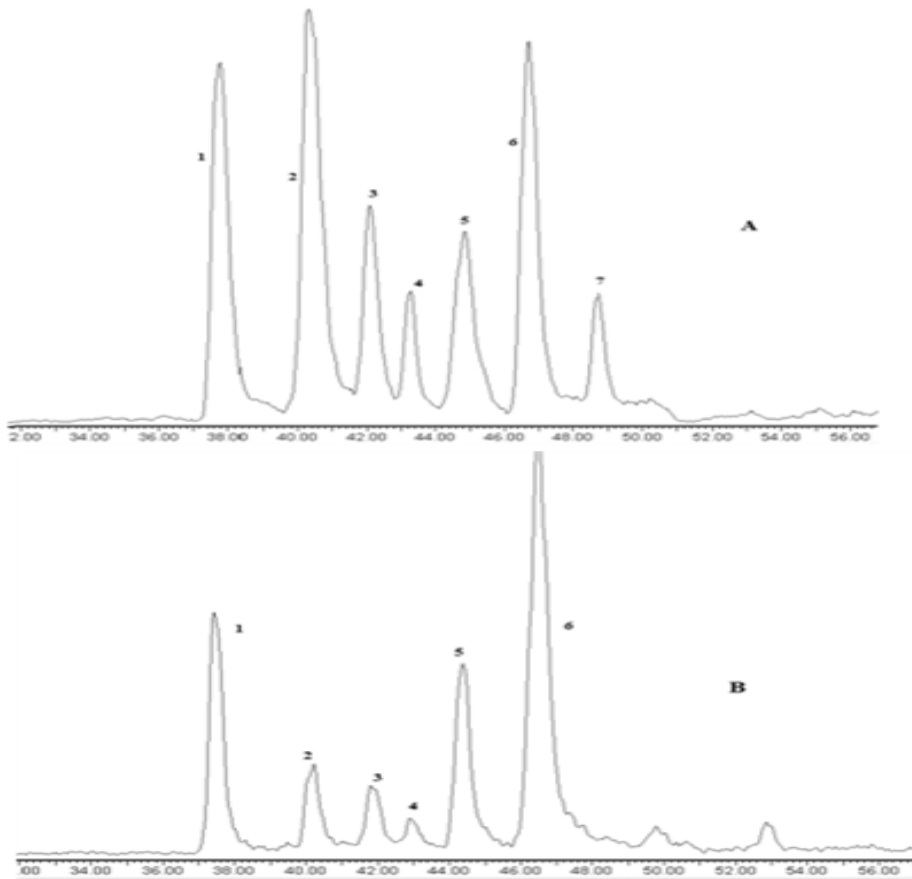
Figure 1: LC–ESI/MS (negative ion mode) of the ethyl acetate fraction from *C. jambhiri*. **A**: Leaves, **B**: Stems. Eriocitrin (**1**), rutin (**2**), diosmetin-6-C-glucoside (**3**), narirutin (**4**), naringin (**5**), hesperidin (**6**), and neohesperidin (**7**).
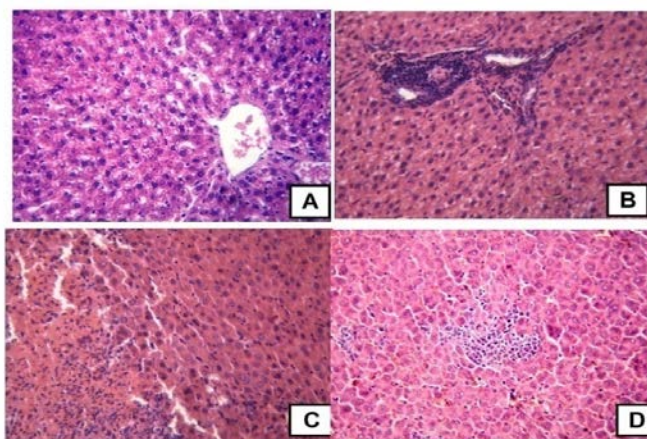

Figure 2: Histopathological changes occurring in rutin or naringin pre-treatment groups after d-GaIN intoxication (staining with hematoxylin and eosin, 200×). (A) untreated control; (B) d-GaIN group, 800 mg/kg i.p.; (C) naringin (40 mg/kg) + d-GaIN; (D) rutin (40 mg/kg) + d-GaIN.
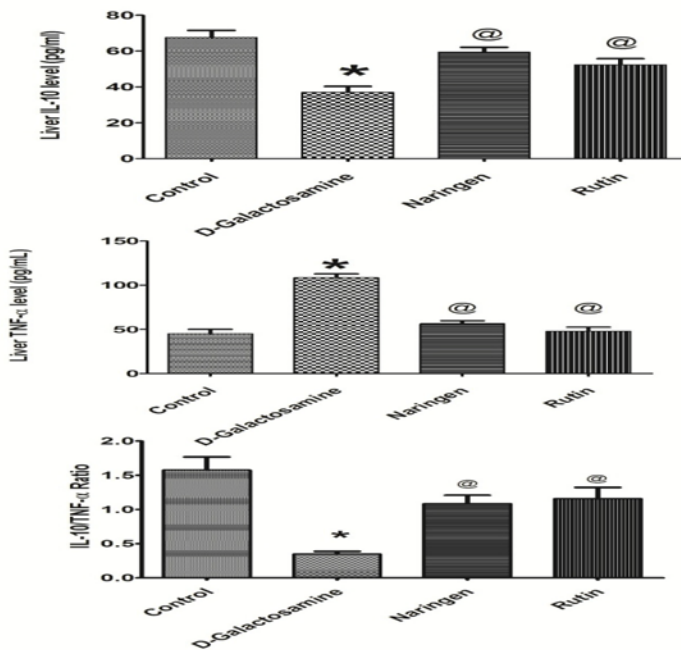
154

Figure 3: Effect of both naringin and rutin on the liver levels of interleukin 10 (Il-10), tumor necrosis factor-alpha (TNF-α) and IL-10/ TNF-α ratio. Each value is the mean ±standard error;* &@ indicate significant difference at $p < 0.05$.
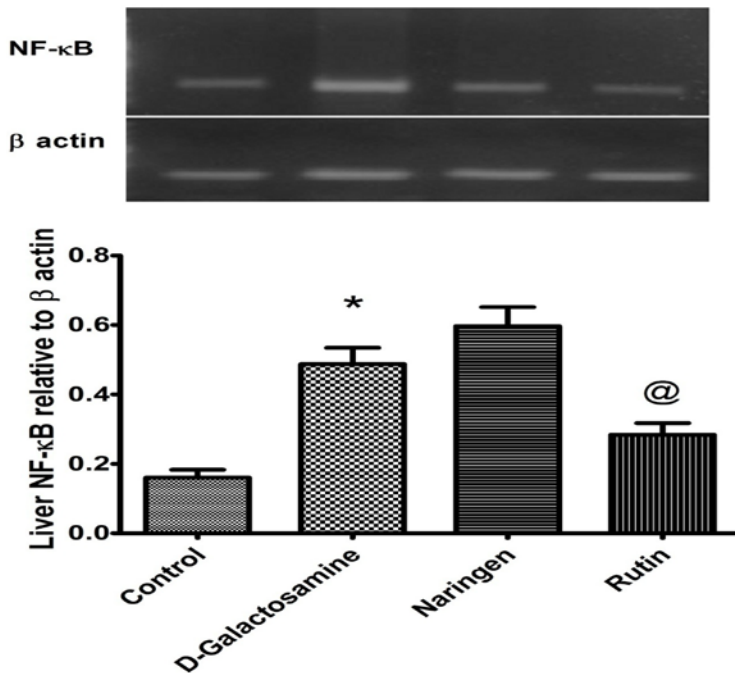

Figure 4: Immunoblotting of nuclear factor kappa b (NF-κB). Densitometric results are expressed as arbitrary units corresponding to signal intensity normalized to β-actin. Values are means ±SE of three experiments performed in duplicate.*$P < 0.05$.